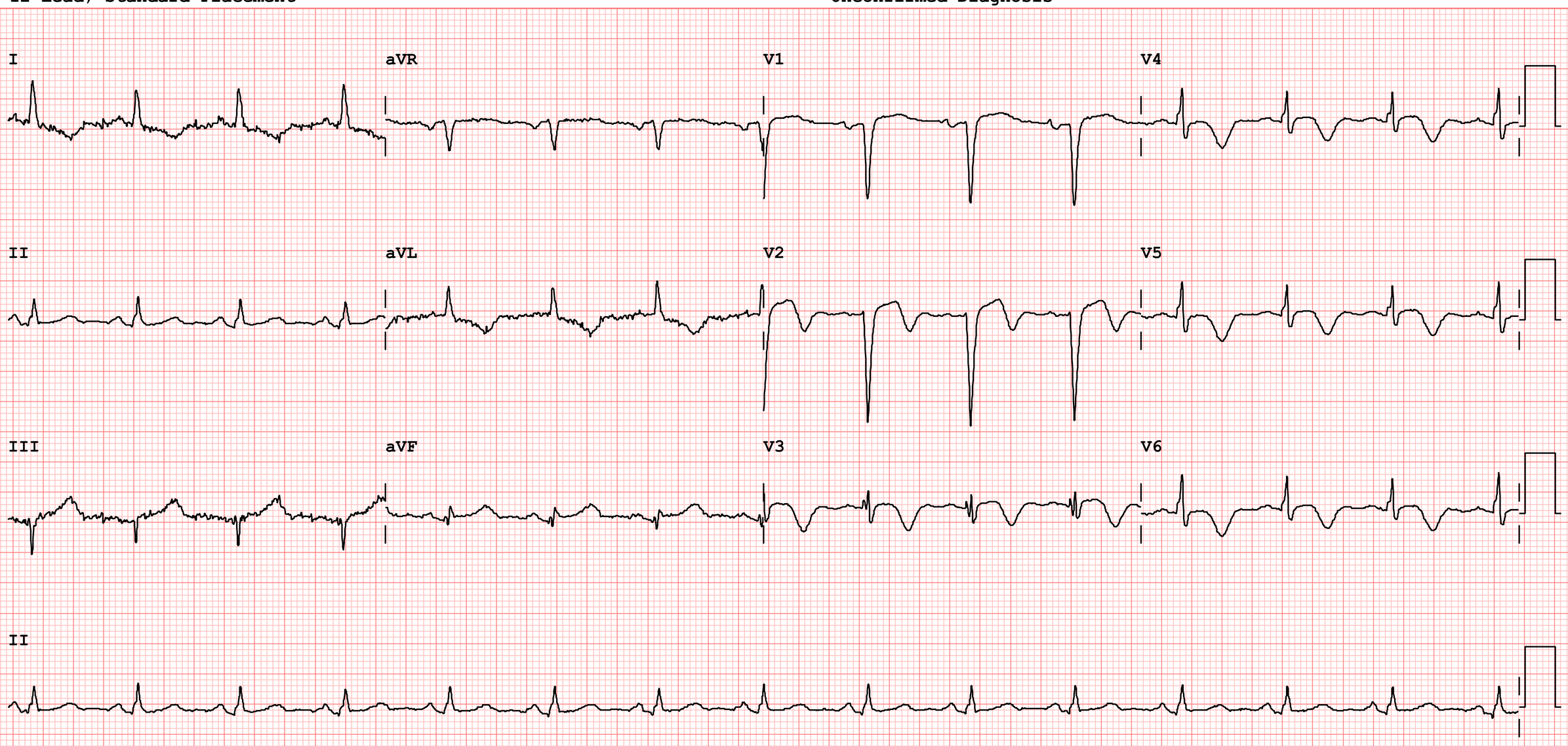
BOLLU RAMCHANDER 20/06/2021 10:56:18

62 Years Male SRINIVASA HEART CENTRE,HNK,WGL.

Rate	87	. SINUS RHYTHM	normal P axis, V-rate 50- 99
RR	690	. BORDERLINE LOW VOLTAGE, EXTREMITY LEADS	all extremity leads <0.6mV
PR	143	. REPOL ABNRM SUGGESTS ISCHEMIA, ANTEROLATERAL	ST dep, T neg, I aVL V2-V6
QRSD	107	. ST ELEVATION, CONSIDER INFERIOR INJURY	ST >0.08mV, II III aVF
QT	394		
QTcB	474		
QTcF	446		
--AXIS--			
P	42		
QRS	11		
T	129		

- ABNORMAL ECG -

12 Lead; Standard Placement Unconfirmed Diagnosis



Device: Speed: 25 mm/sec Limb: 10 mm/mV Chest: 10.0 mm/mV F 60~ 0.15-150 Hz 100B CL P?